







Figure 1. Chest computed tomography at the moment of diagnosis of chronic eosinophilic pneumonia



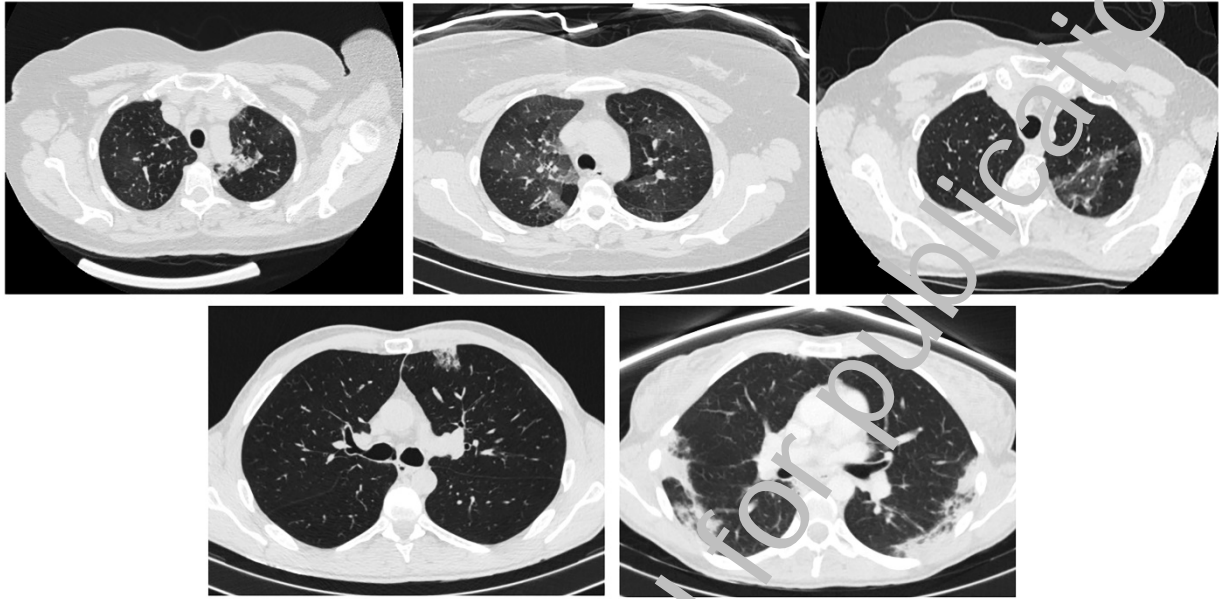

Manuscript accepted for publication